

Imagerie des Principales Pathologies Plexiques

Professeur Denis DUCREUX

MD, PhD, HDR, PUPH

Neuroradiologue

Ancien Chef de Service, APHP



EPU du 08/06/2022



Sommaire :

- Anatomie
- Séquences IRM

Plexus Brachial :

- Défilé Thoraco-Brachial
- Plexite radique
- Trauma
- Tumeurs

Plexus Lombaire :

- Plexite radique
- Diabète
- Pathologies tumorales
- Méralgie paresthésique



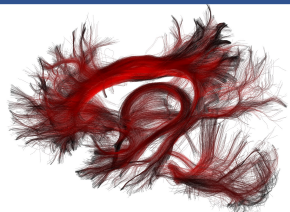

Plexus Brachial : Anatomie

Plexus brachial



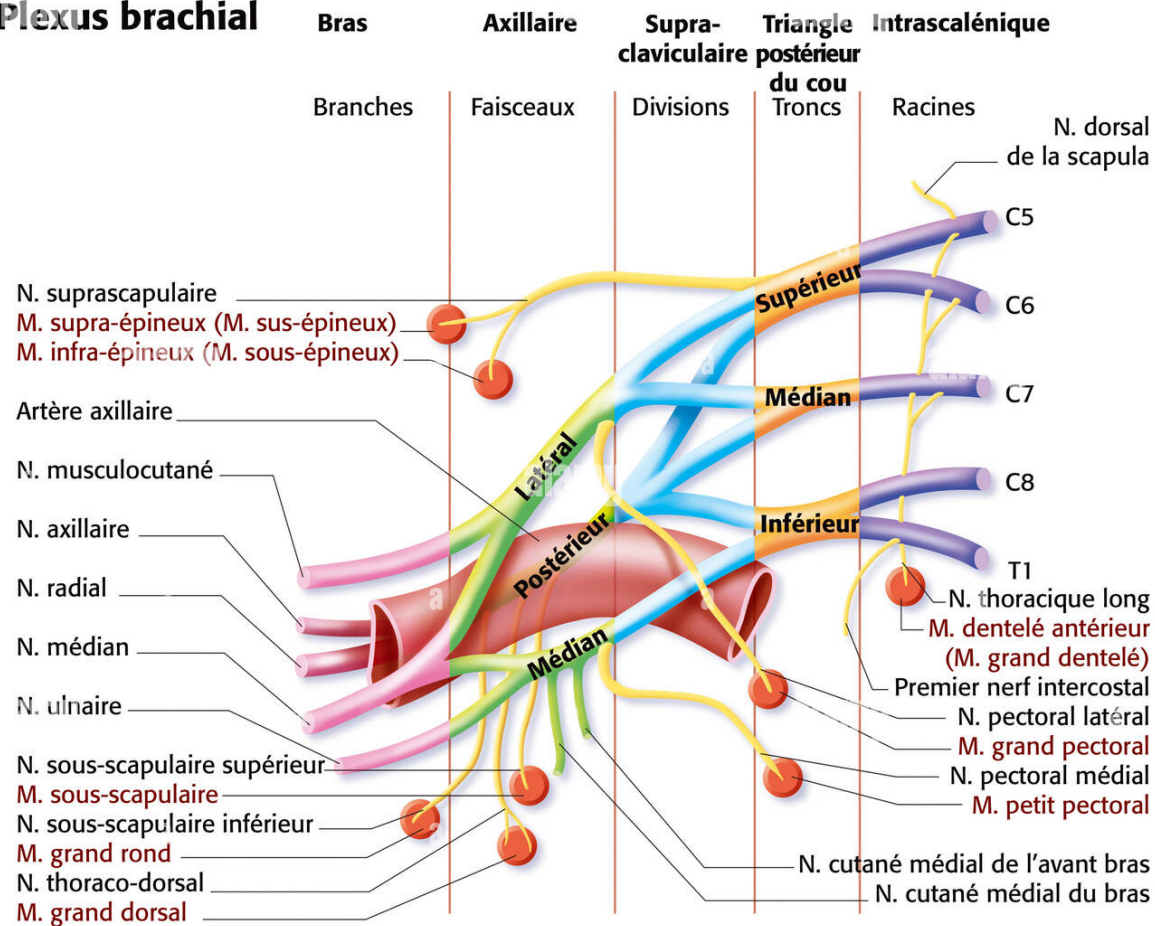

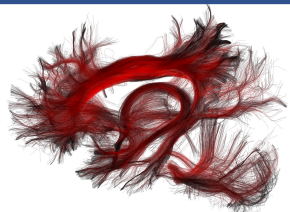

EPU du 08/06/2022

Plexus Lombaire : Anatomie



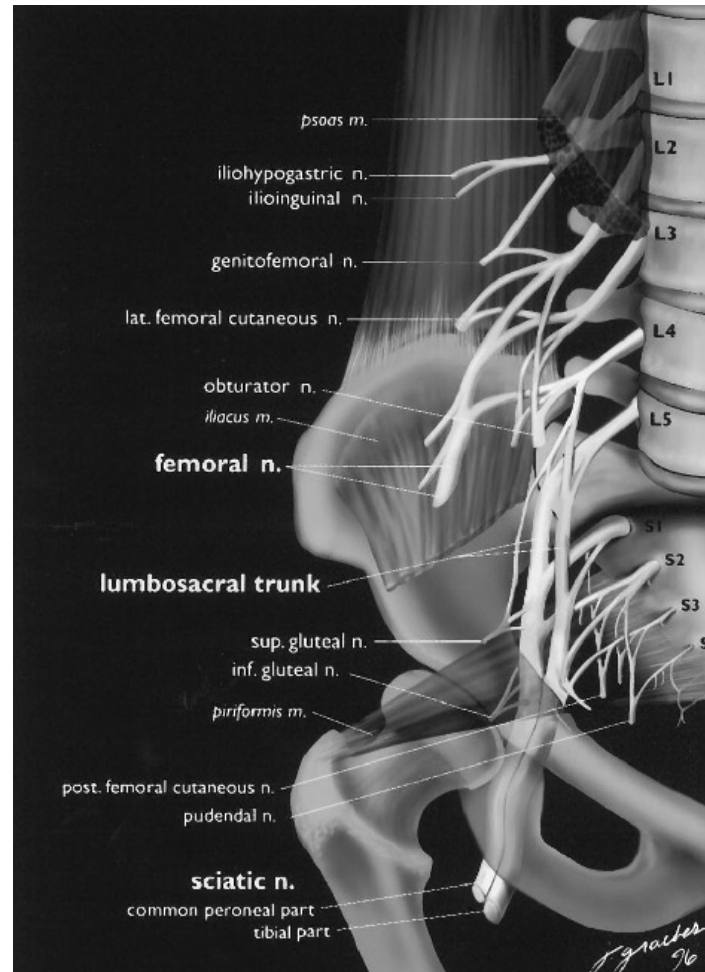

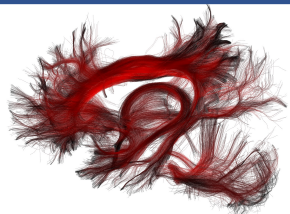

EPU du 08/06/2022



Plexus : Séquences en IRM



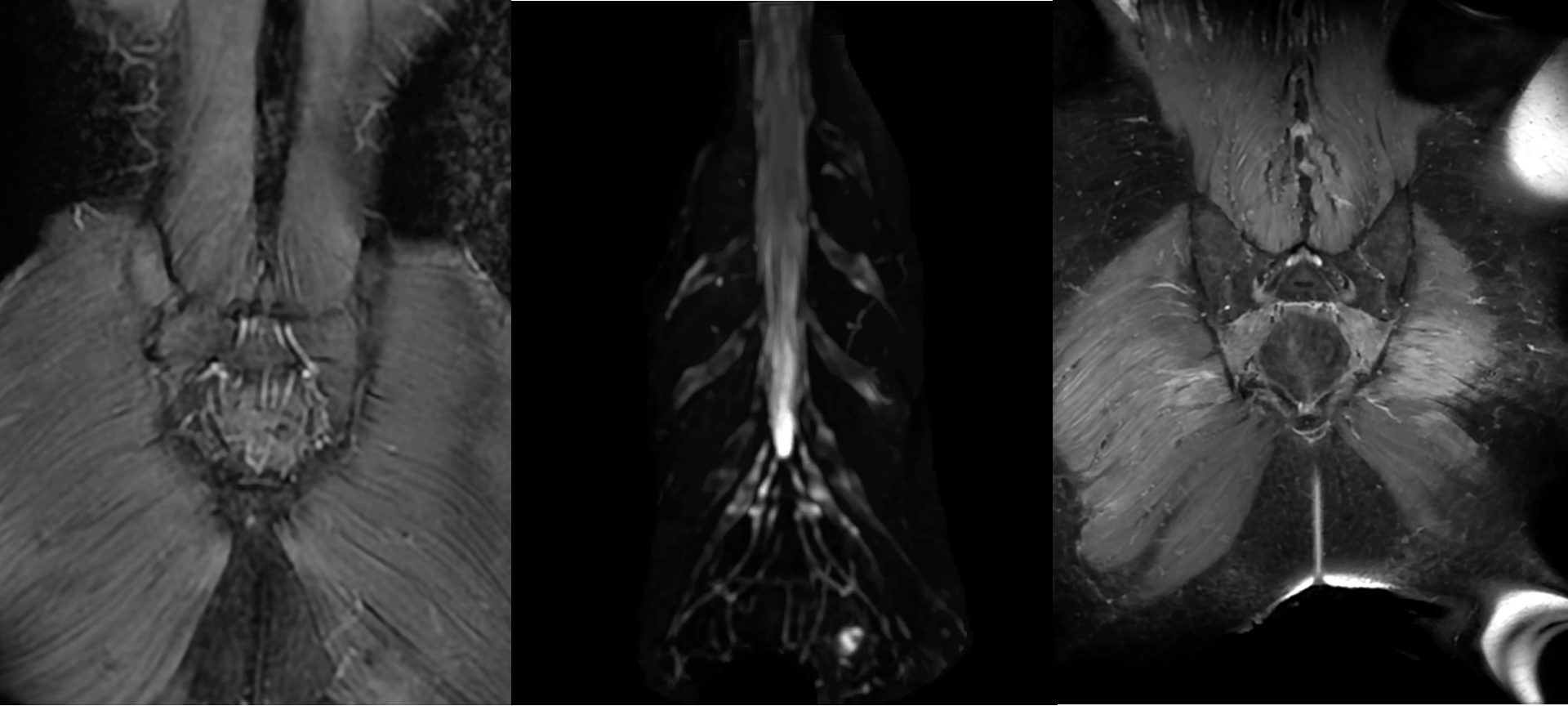

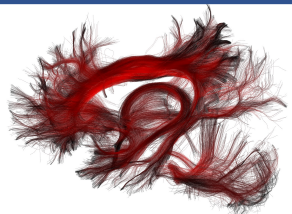

EPU du 08/06/2022



Plexus Brachial : Défilé Thoracique



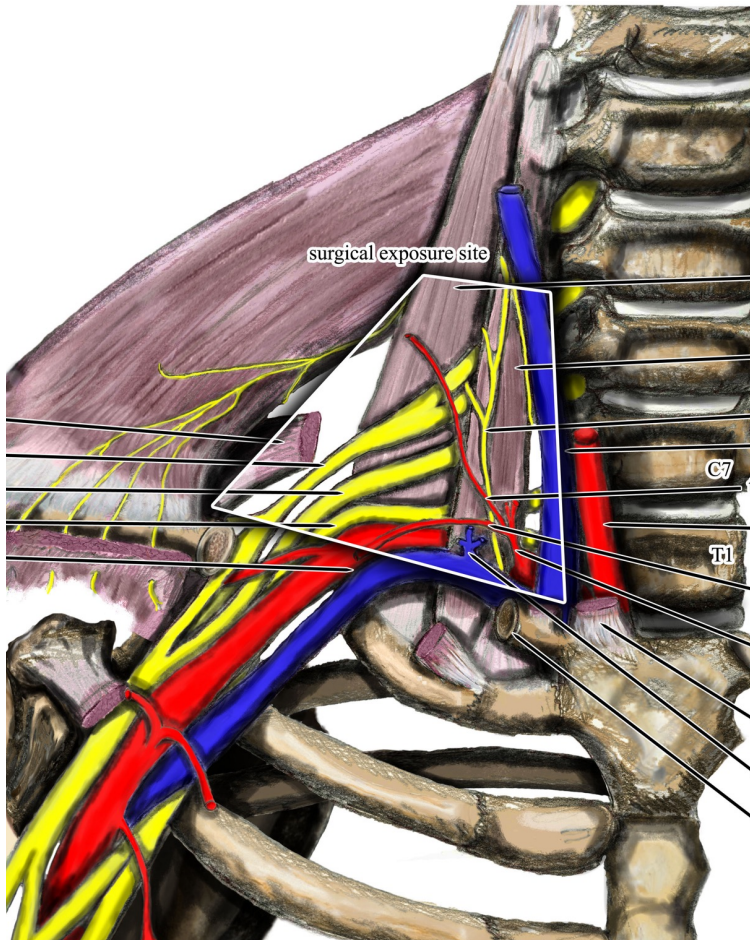

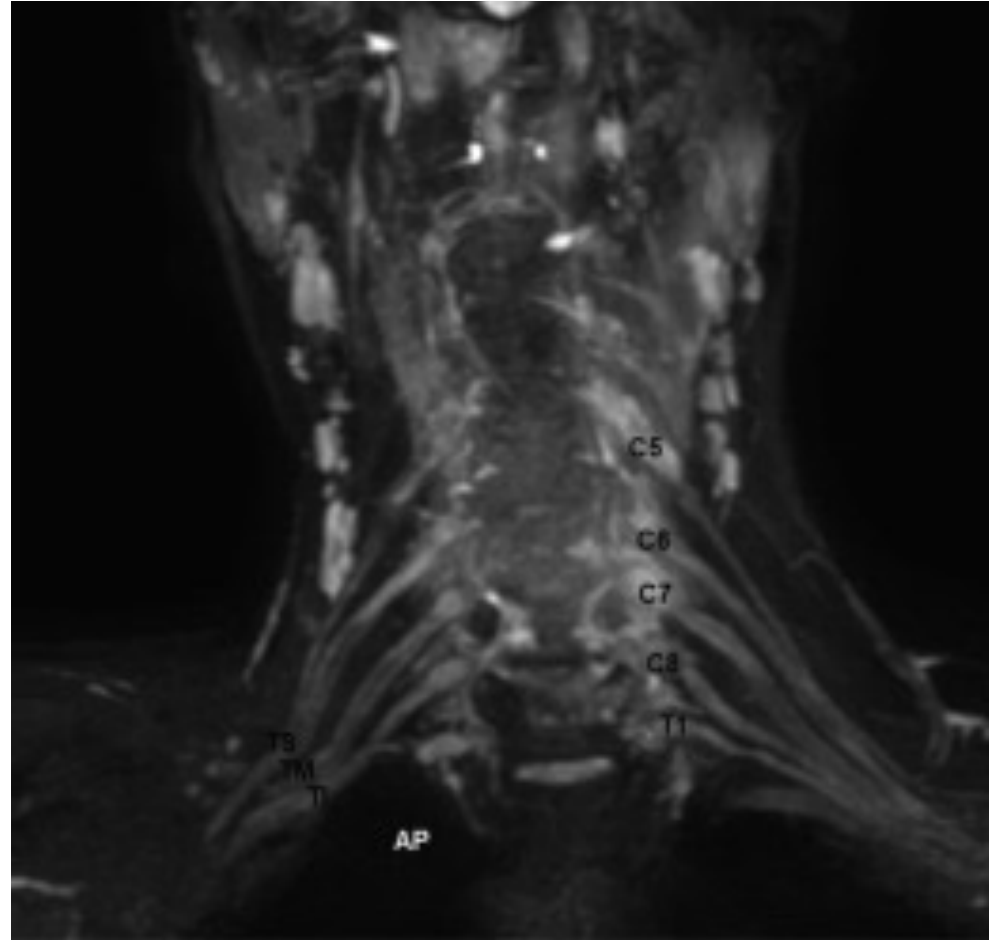

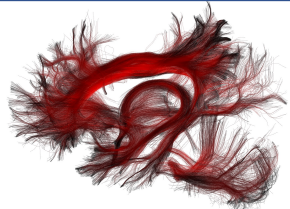

EPU du 08/06/2022



Plexus Brachial : Radique



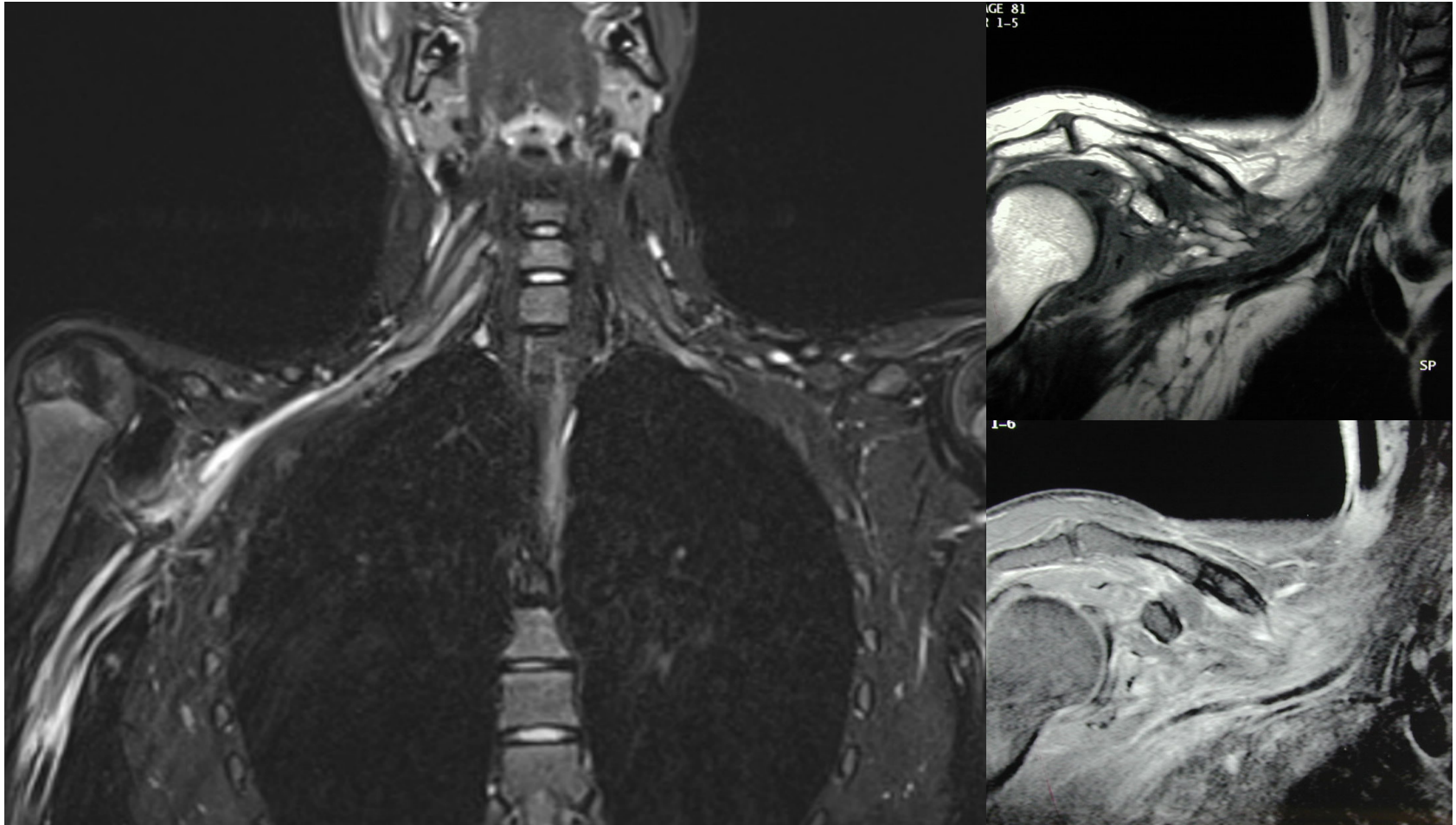

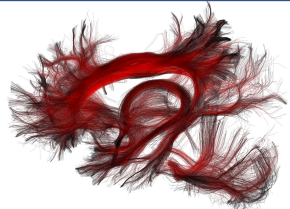

EPU du 08/06/2022



Plexus Brachial : Traumatique



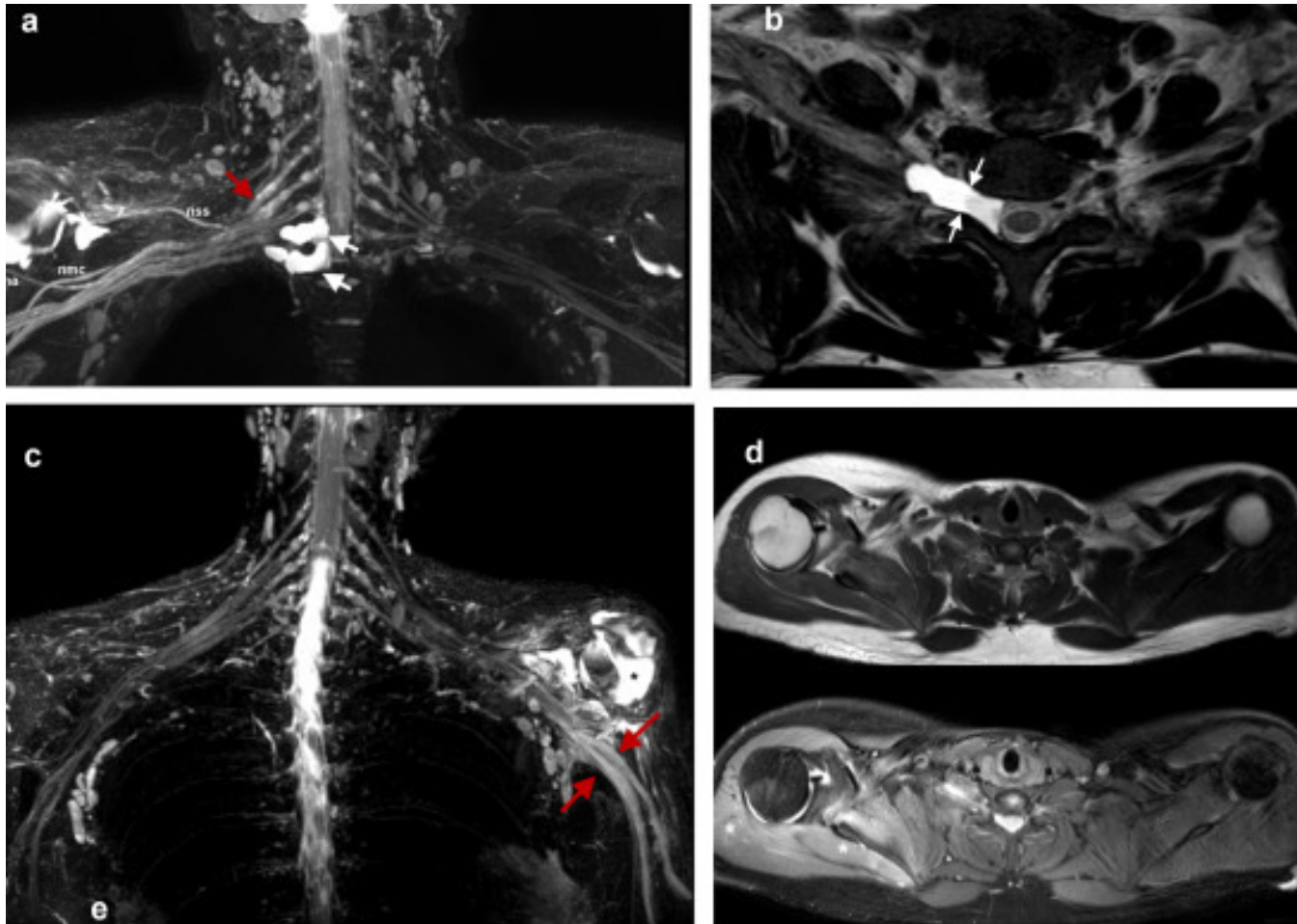

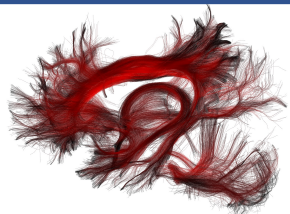

EPU du 08/06/2022



Plexus Brachial : Tumeurs



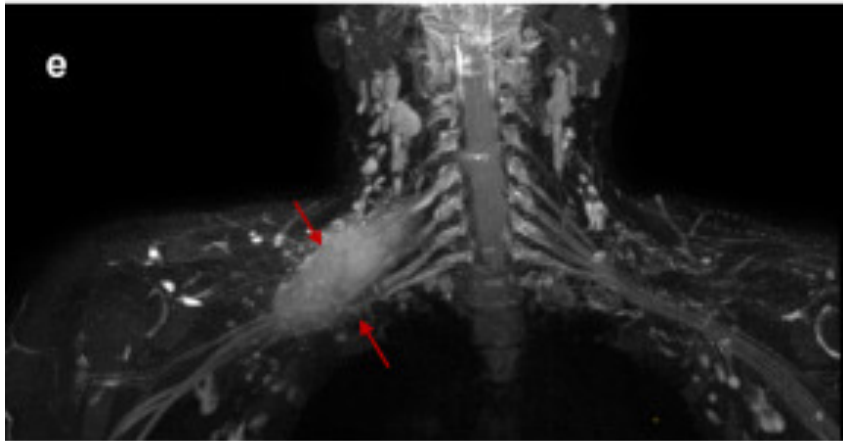

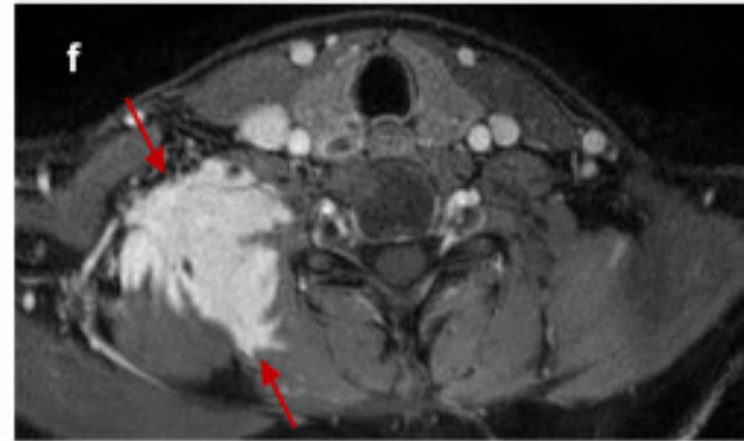

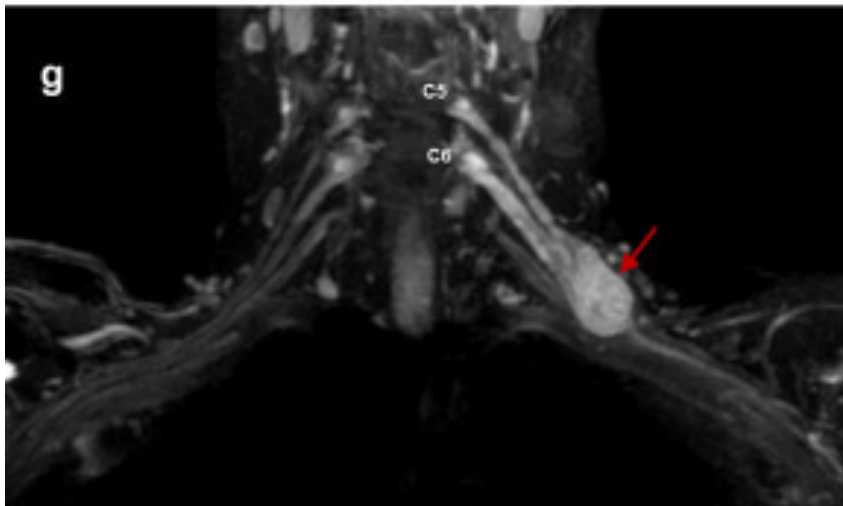

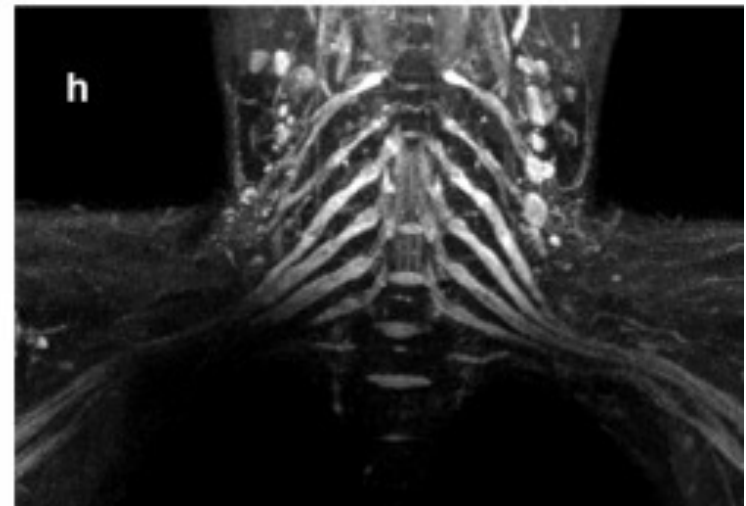

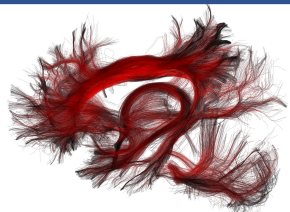

EPU du 08/06/2022

Plexus Lominaire : Radique



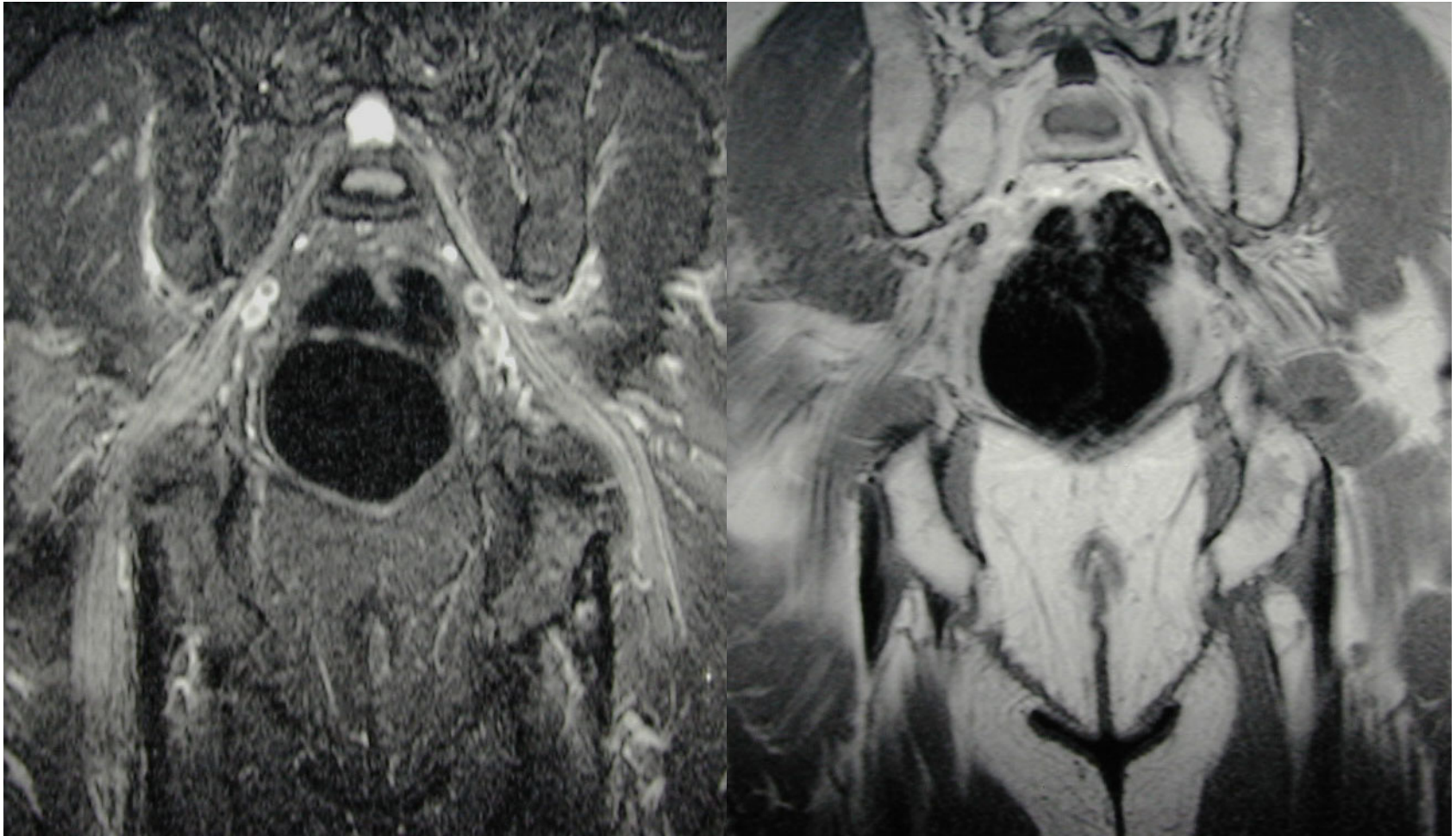

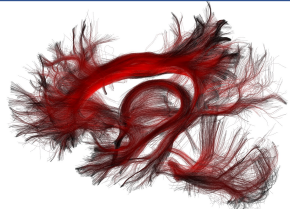

EPU du 08/06/2022

Plexus Lominaire : Diabetique



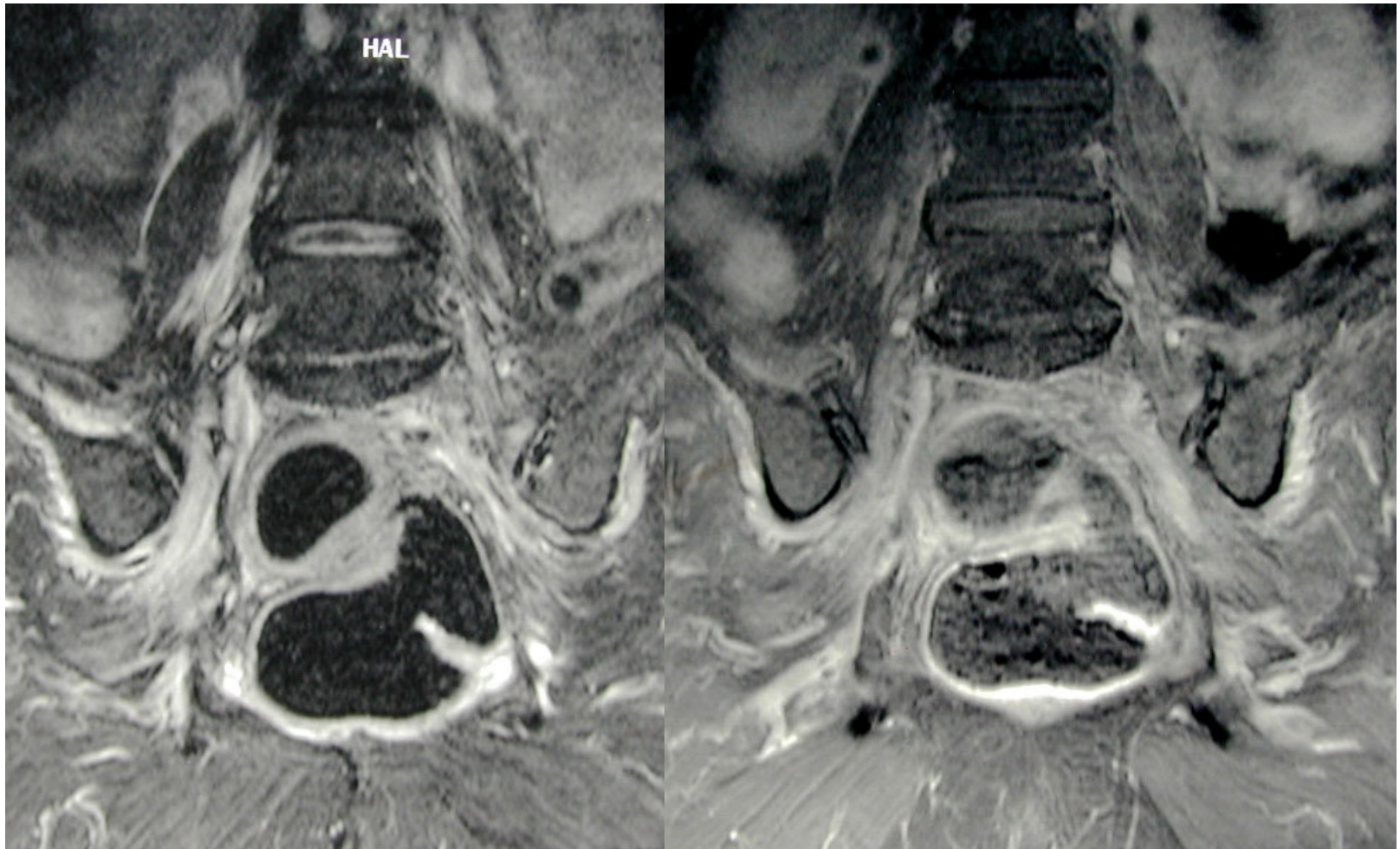

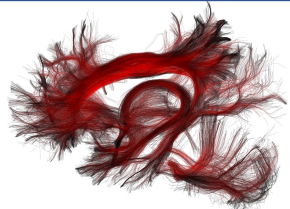

EPU du 08/06/2022

Plexus Lombaire : Tumeurs



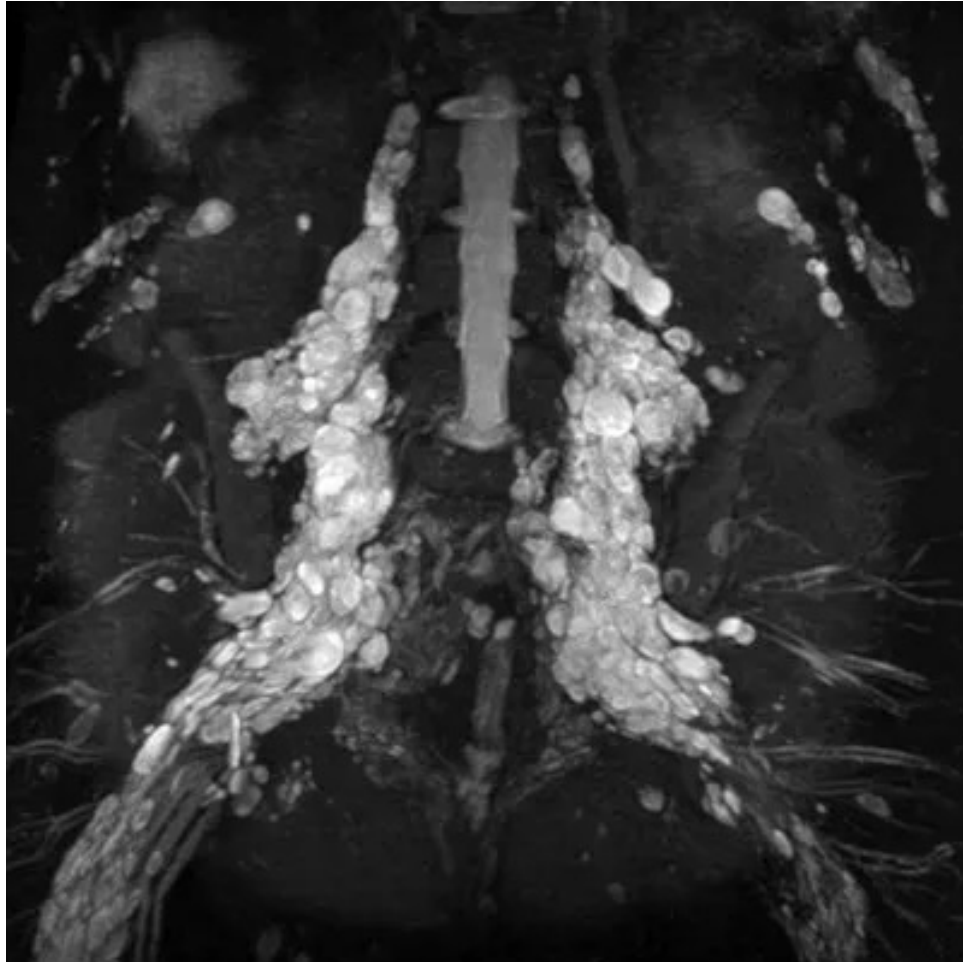

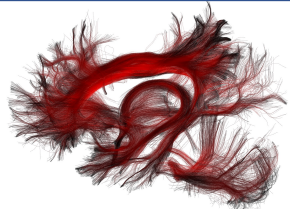

EPU du 08/06/2022



Plexus Lombaire : Méralgie



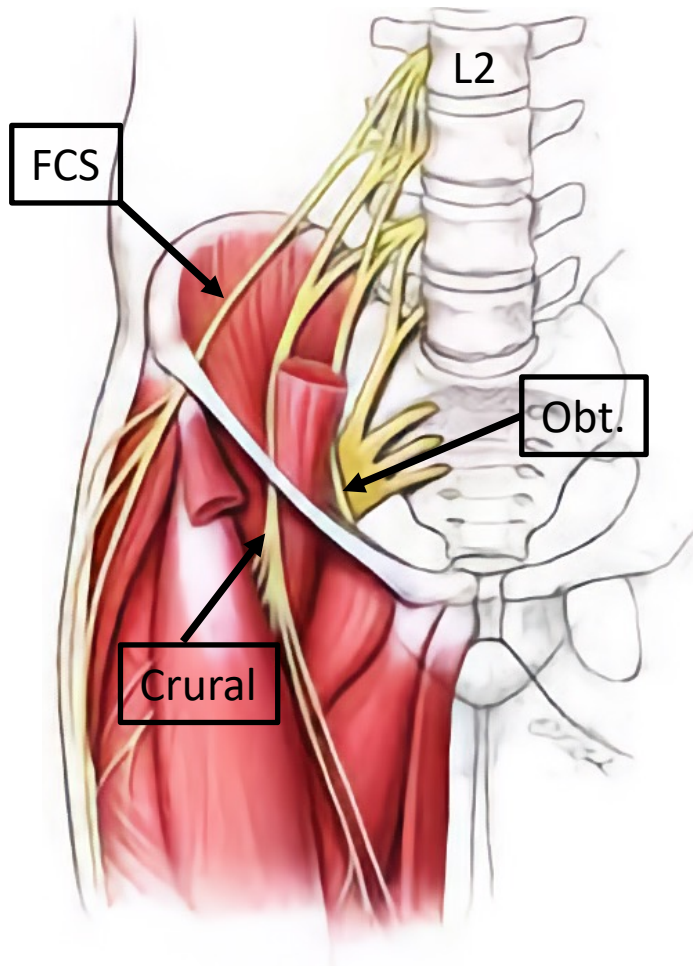

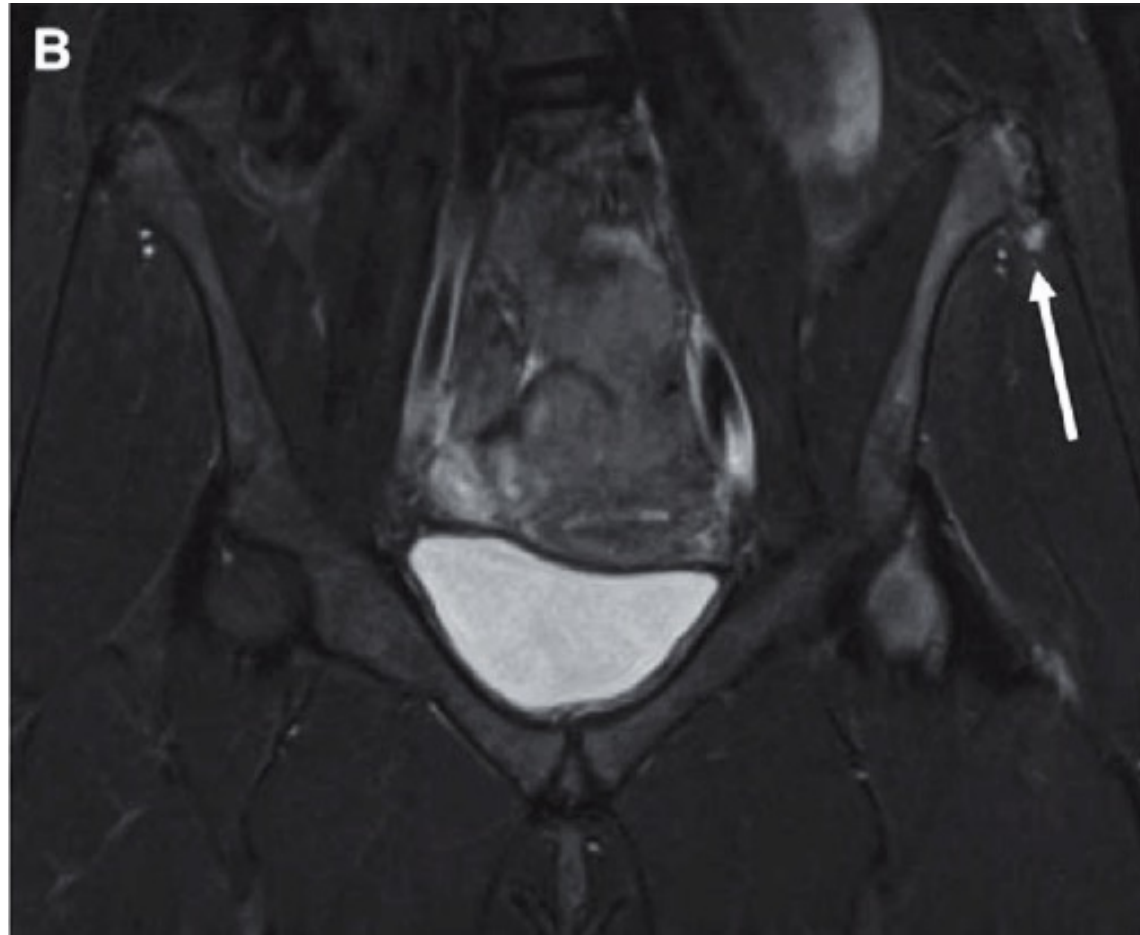

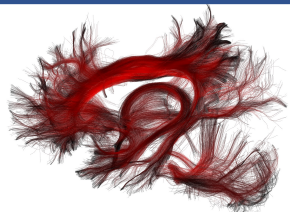

EPU du 08/06/2022

Plexus : Tractographie



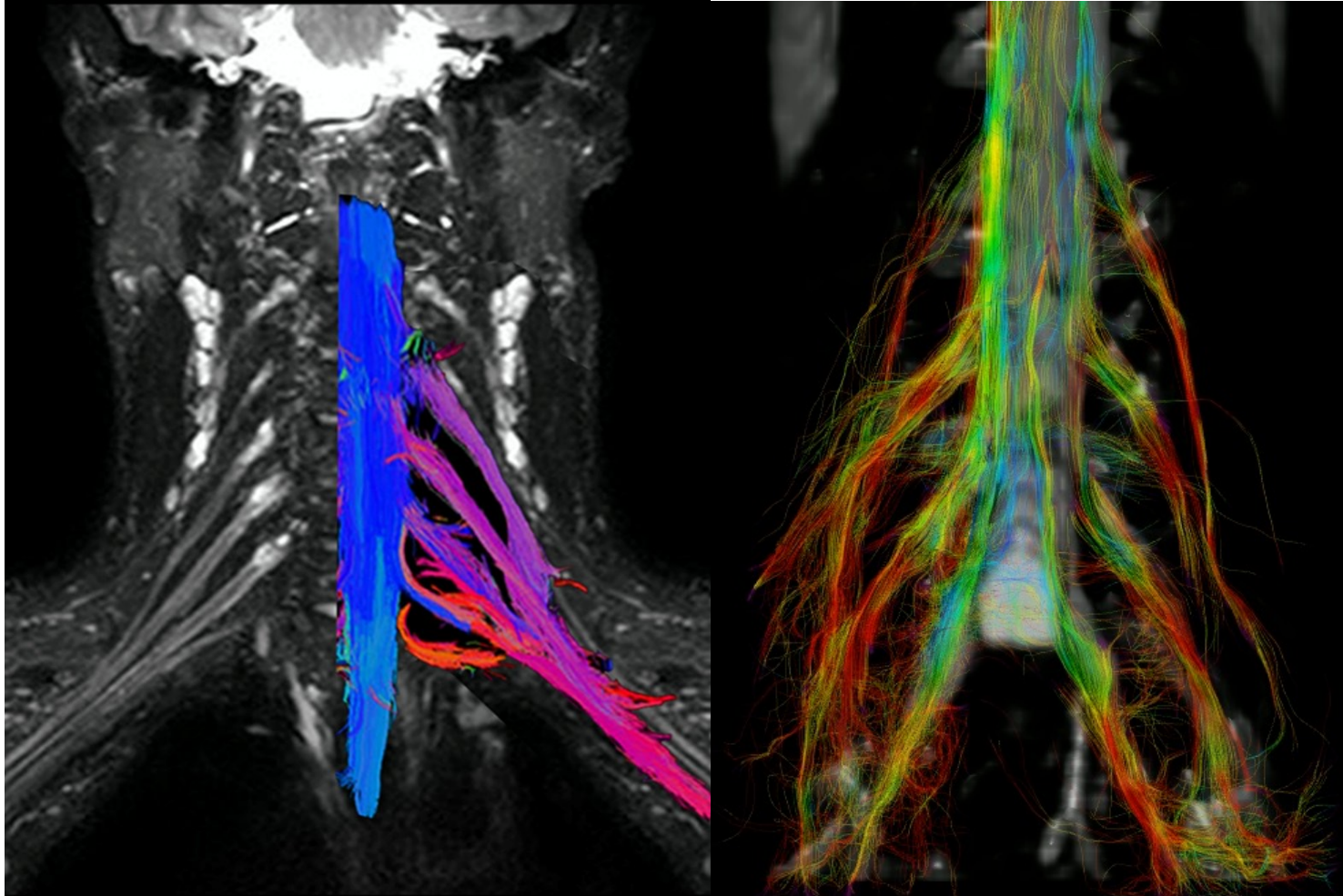

EPU du 08/06/2022



Merci de votre
Attention 😊



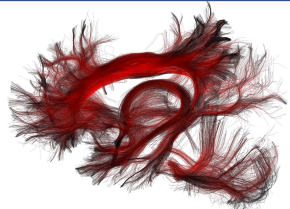

EPU du 08/06/2022

